



5th Congress of the European Academy of Neurology Oslo, Norway, June 29 - July 2, 2019

Hands-on Course 14

EAN/ESNCH: Neurosonology - contemporary and future developments (Level 2)

Diagnosis and management of traumatic nerve lesions

Daniele Coraci Rome, Italy

Email: danielecoraci@aol.com

Conflict of Interest



In relation to this presentation and manuscript:

☐ the Author has no conflict of interest in relation to this manuscript.











DIAGNOSIS AND MANAGEMENT OF TRAUMATIC NERVE LESIONS

Daniele Coraci, MD

Clinical exam

Diagnostic hypothesis

Neurophysiological exam

Function assessment

<u>Ultrasonographic exam</u>

Morphology assessment







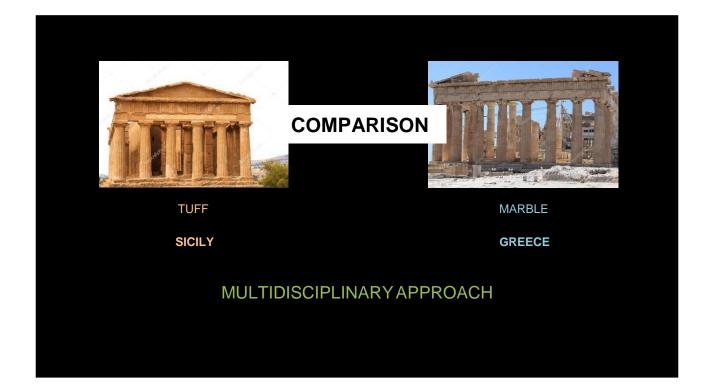

NEUROPHYSIOLOGICAL TESTS

- Motor conduction study
- Sensory conduction study
- Needle electromyography
- F wave
- Motor evoked potentials
- Sensory evoked potentials
- Laser evoked potentials



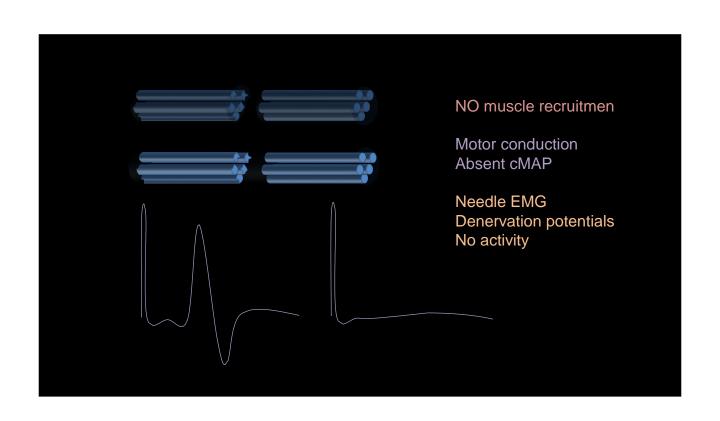

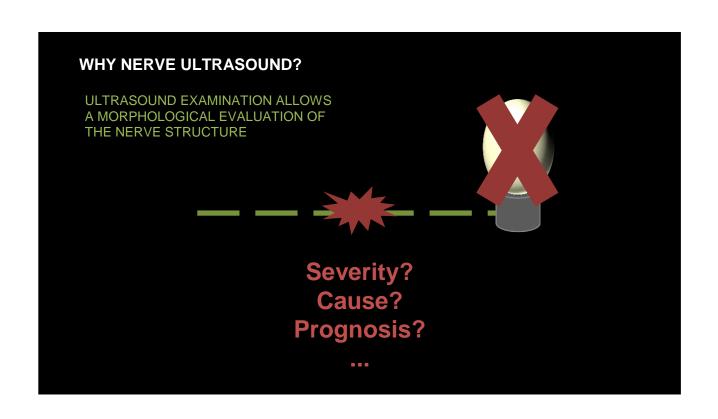

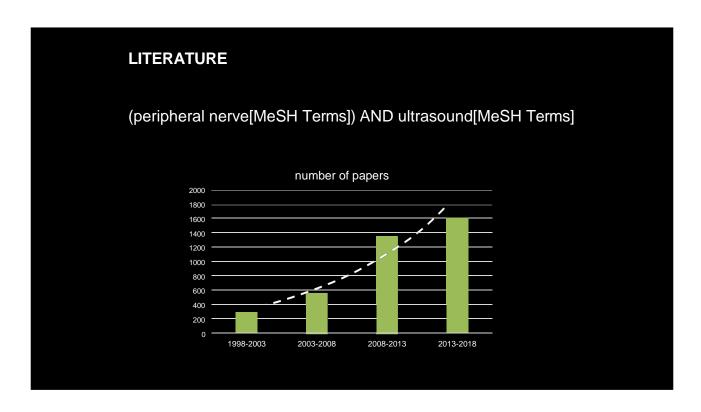

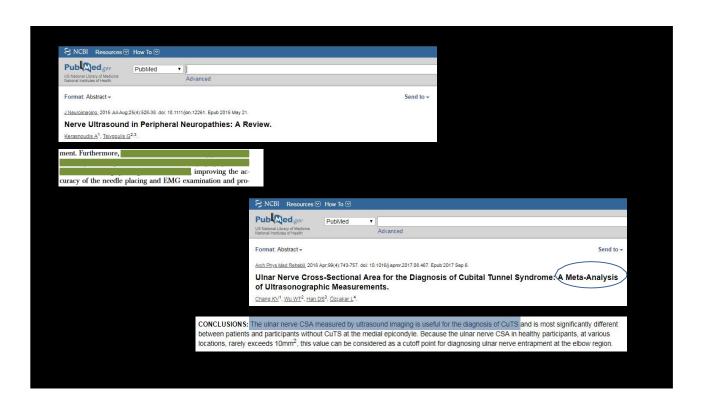

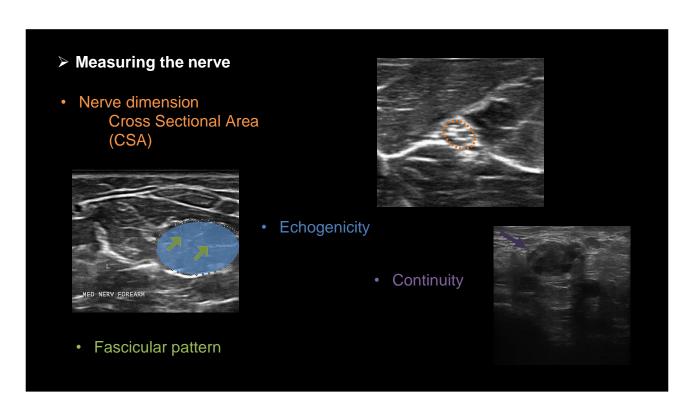

Extension of the portion of the nerve pathological (Distance between the stumps in case of neurotmesis)

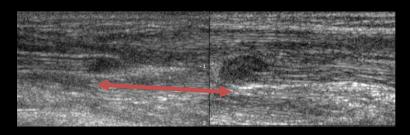

ULTRASOUND CAN
DISTINGUISH
AXONOTMESIS FROM
NEUROTMESIS



> Main nerve structures

Nerves that you can assess: potentially all the structures above the bone

- Median
- ➤ Ulnar
- > Radial
- > Fibular
- ➤ Tibial
- Sciatic
- Sural

- Cervical roots
- Brachial plexus

Explore the nerve structure even where it is not easily viewable

Dynamic evaluation

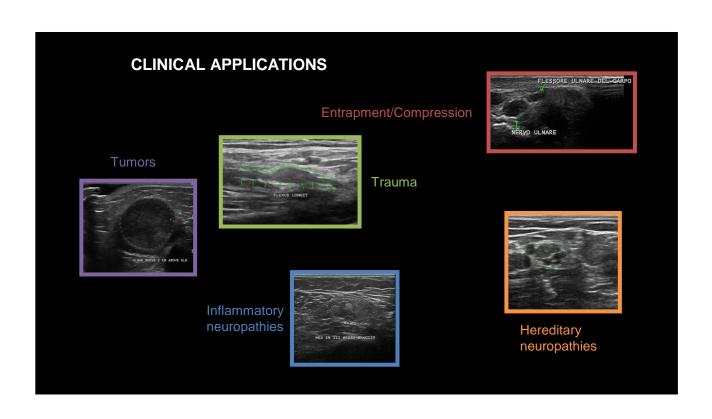

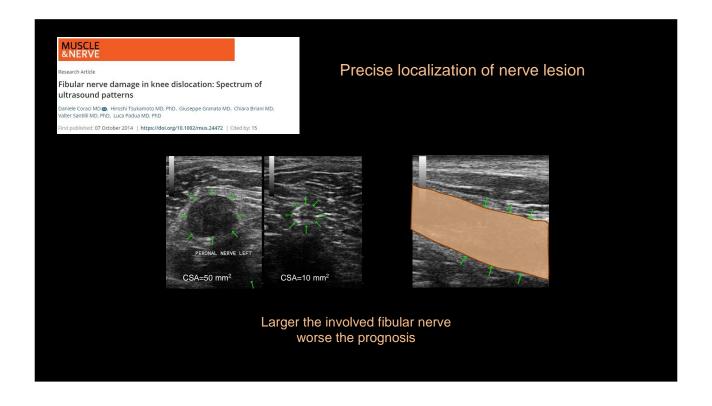

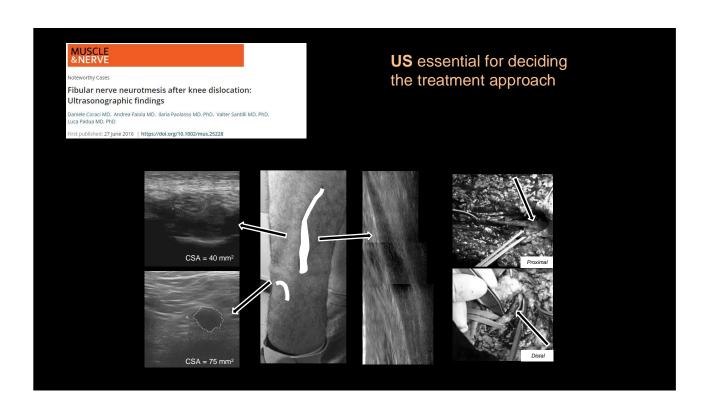

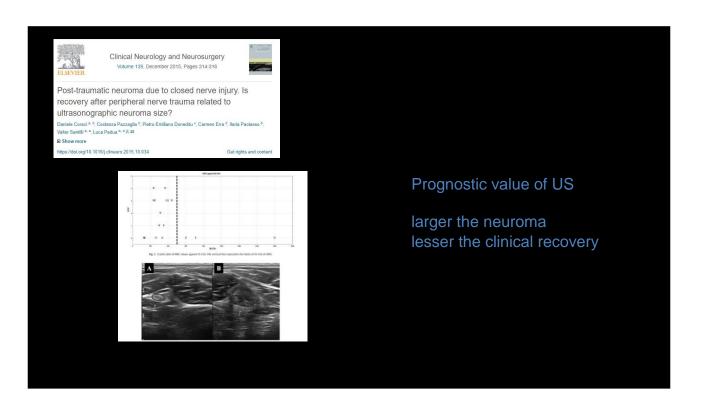

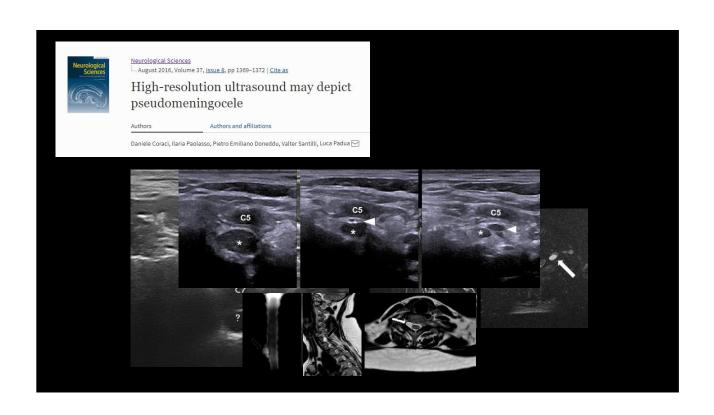

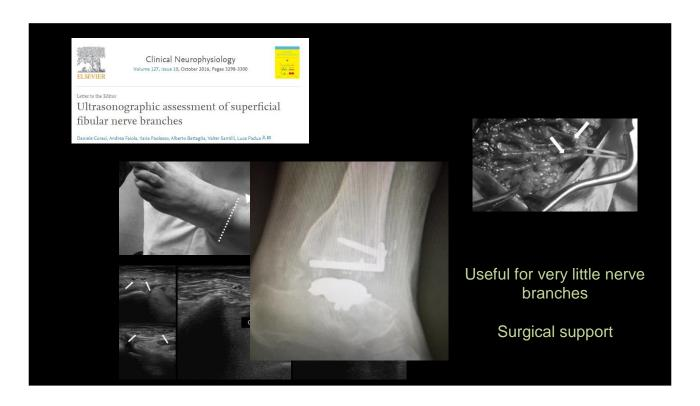

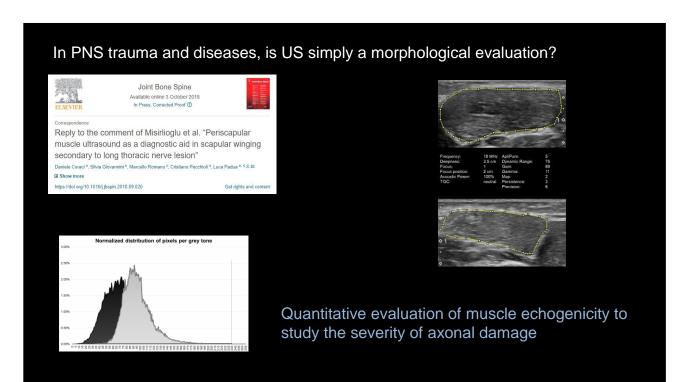

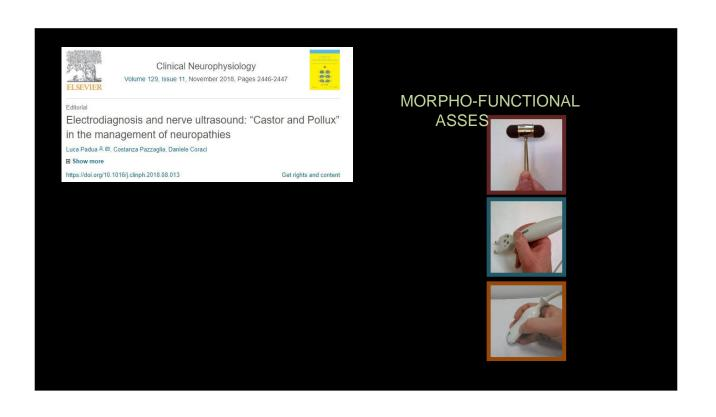

US in traumas

- · Ultrasound is a tool able to locate PNS lesion
- Nerve ultrasound evaluation completes clinical and neurophysiological ones
- Nerve ultrasound provides useful information for diagnosis, prognosis, therapeutic and rehabilitative approach and follow-up
- Ultrasound provides morphological information, useful for surgical treatment

